

BUKTI KORESPONDENSI



ISSN: 13412051
Volume 25, Issue 05, May, 2020

A 61 Years-Old Male Patient With Giant Bladder Stone Weighed Almost 1000 grams

Eriawan Agung Nugroho¹, Rizky Aditya Fardhani², Igor Rizkia Syahputra², Jihan Muthi Farhana³, Pramesti Darojah³

Staff of Department of Urology, Faculty of Medicine Diponegoro University, dr. Kariadi General Hospital,
Semarang, Indonesia¹

General Surgery Resident, Faculty of Medicine Diponegoro University, dr. Kariadi General Hospital,
Semarang, Indonesia²

Cooperative-assistant Student, Faculty of Medicine Diponegoro University, dr. Kariadi General Hospital,
Semarang, Indonesia³



Bukti Submit Artikel

No	Perihal	Tanggal
1	Bukti Submit Paper	16 April 2020
2	Bukti Paper diterima	17 April 2020
3	Bukti Payment Paper	17 April 2020
4	Bukti Publish Paper	22 Mei 2020

1. Bukti Submit Paper



2. Bukti Paper di terima



3. Bukti Payment Paper

Your payment has been successful! ➤

Kotak Masuk x



International Medical Journal <no-reply@seronijihou.com>
kepada saya ▾

Jum, 17 Apr 2020, 08.14



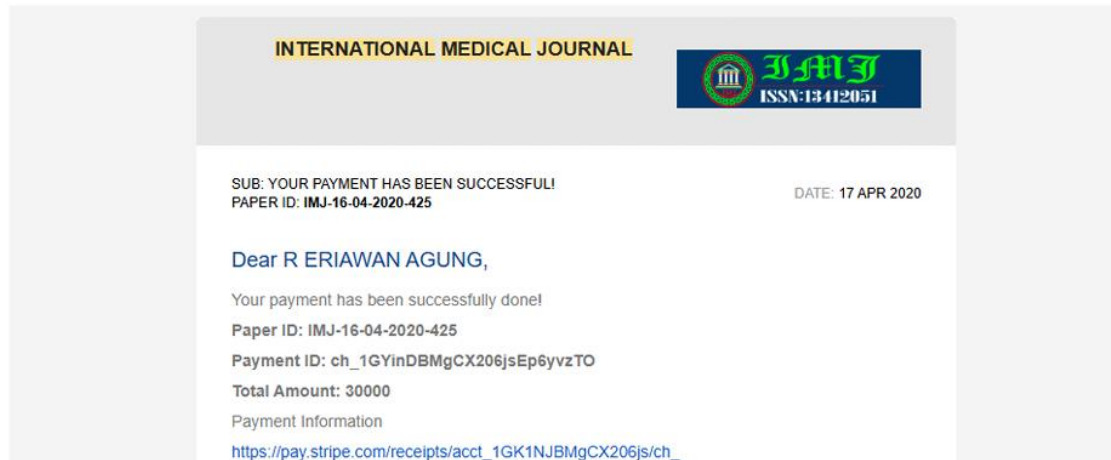

4. Bukti Publish Paper

Congratulations! Your paper has been Published. ➤

Kotak Masuk x



International Medical Journal <no-reply@seronijihou.com>
kepada saya ▾

Sab, 23 Mei 2020, 00.41

